

Section Editor John J. Millichap, MD

Teaching Neuro Images:

Hyperintense acute reperfusion marker in ischemic stroke with transient symptoms

Cristiane Borges Patroclo, MD, MSc

Figure

Miguel Rossi Picanço, MD

Alexandre Camilo Nascimento Bandeira, MD

Valério Silva de Carvalho, Jr., MD Daniel da Cruz Bezerra,

Correspondence to Dr. Patroclo: crispatroclo@yahoo.com.br

MD, PhD

Hyperintense acute reperfusion marker in correspondence with acute ischemic lesion without evidence of hemorrhage

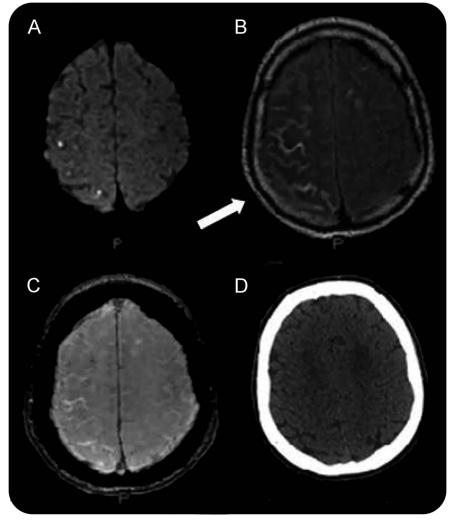

(A) Acute ischemic lesions on diffusion-weighted imaging. (B) CSF space enhancement on fluid-attenuated inversion recovery (white arrow). (C, D) No signs of hemorrhage on T2* susceptibility-weighted angiography (C) or CT (D).

A 67-year-old man with 45-minute onset left hemiparesis underwent 3.0T gadolinium-enhanced MRI (reported iodine contrast allergy) with right frontoparietal small infarcts on diffusion-weighted images without vascular obstruction. No reperfusion therapy was given due to complete spontaneous symptoms regression. Twenty-four

hours later, a second MRI showed right parietal CSF space enhancement on fluid-attenuated inversion recovery. Neither MRI nor CT had sign of hemorrhage (figure).

The hyperintense acute reperfusion marker is an early and transient blood-brain barrier disruption sign caused by leakage of gadolinium-based

Download teaching slides: Neurology.org

From Hospital Pro-Cardiaco, Rio de Janeiro, Brazil.

Go to Neurology.org for full disclosures. Funding information and disclosures deemed relevant by the authors, if any, are provided at the end of the article.

contrast into the CSF.¹ Caution must be taken to avoid misinterpreting it as subarachnoid hemorrhage.²

AUTHOR CONTRIBUTIONS

Dr. Cristiane Borges Patroclo and Dr. Miguel Rossi Picanço wrote the manuscript. Dr. Alexandre Camilo Nascimento Bandeira, Dr. Valério Silva de Carvalho Jr., and Dr. Daniel da Cruz Bezerra reviewed the manuscript.

STUDY FUNDING

No targeted funding reported.

DISCLOSURE

The authors report no disclosures relevant to the manuscript. Go to Neurology.org for full disclosures.

REFERENCES

- Köhrmann M, Struffert T, Frenzel T, Schwab S, Doerfler A. The hyperintense acute reperfusion marker on fluid-attenuated inversion recovery magnetic resonance imaging is caused by gadolinium in the cerebrospinal fluid. Stroke 2012;43:259–261.
- Marder CP, Narla V, Fink JR, Tozer Fink KR. Subarachnoid hemorrhage: beyond aneurysms. AJR Am J Roentgenol 2014;202:25–37.



Teaching Neuro Images: Hyperintense acute reperfusion marker in ischemic stroke with transient symptoms

Cristiane Borges Patroclo, Miguel Rossi Picanço, Alexandre Camilo Nascimento Bandeira, et al.

Neurology 2016;86;e19-e20 DOI 10.1212/WNL.0000000000002262

This information is current as of January 11, 2016

Updated Information & including high resolution figures, can be found at:

Services http://www.neurology.org/content/86/2/e19.full.html

Supplementary Material Supplementary material can be found at:

http://www.neurology.org/content/suppl/2016/01/09/WNL.000000000

0002262.DC1.html

References This article cites 2 articles, 1 of which you can access for free at:

http://www.neurology.org/content/86/2/e19.full.html##ref-list-1

Subspecialty Collections This article, along with others on similar topics, appears in the

following collection(s):

All Imaging

http://www.neurology.org//cgi/collection/all_imaging

Embolism

http://www.neurology.org//cgi/collection/embolism

Infarction

http://www.neurology.org//cgi/collection/infarction

MRI

http://www.neurology.org//cgi/collection/mri

Subarachnoid hemorrhage

http://www.neurology.org//cgi/collection/subarachnoid_hemorrhage

Permissions & Licensing Information about reproducing this article in parts (figures, tables) or in

its entirety can be found online at:

http://www.neurology.org/misc/about.xhtml#permissions

Reprints Information about ordering reprints can be found online:

http://www.neurology.org/misc/addir.xhtml#reprintsus

Neurology ® is the official journal of the American Academy of Neurology. Published continuously since 1951, it is now a weekly with 48 issues per year. Copyright © 2016 American Academy of Neurology. All rights reserved. Print ISSN: 0028-3878. Online ISSN: 1526-632X.

